

ORIGINAL ARTICLE

A comparative study of homoeopathic medicine – *Sulphur* with the Multidrug therapy in the treatment of paucibacillary leprosy

D. Chakraborty, P. Das¹, A. K. Dinda², U. Sengupta, T. Chakraborty³, J. Sengupta

Access this article online Website: www.ijrh.org DOI: 10.4103/0974-7168.166375 Quick Response Code:

ABSTRACT

Background: Substantial number of patients with paucibacillary leprosy may still have active skin lesions at the end of MD treatment because of the continuing immune responses, though this does not denote failure of treatment. A clinical trial was conducted to compare efficacy of a homoeopathic medicine with MDT for the cure of leprosy.

Aim: To compare the effect of a homoeopathic medicine – *Sulphur* with the Multi drug in the treatment of Paucibacillary leprosy according to WHO guidelines.

Materials and Methods: Out of total 90 patients enlisted, 60 confirmed Borderline Tuberculoid (BT) leprosy patients of the age 14 years to less than 60 years were registered under this trial. All the patients were allotted a precoded number, randomly and equally divided in two groups. One group was treated with *Sulphur* in 200 potency in liquid orally once in week for two years and the other group received Paucibacillary (PB) regimen as recommended by WHO. At the end of two years findings were corroborated.

Results: The study showed that MDT therapy (PB regimen) and homoeopathic medicine were found equally effective as histopathology of skin showed no granulomatous lesion. The most significant clinical sign observed in all cases treated with *Sulphur* was reappearance of normal skin colour and regain of loss of sensation of the skin lesion.

Conclusions: MD therapy (PB regimen) and homoeopathic medicine were found equally effective. The patients of paucibacillary leprosy could get rid of the skin symptoms if treatment with *Sulphur* (is also given with MDT).

Keywords: Homoeopathic medicine, Leprosy, Mycobacterium leprae, Multidrug therapy, Sulphur

This is an open access article distributed under the terms of the Creative Commons Attribution-NonCommercial-ShareAlike 3.0 License, which allows others to remix, tweak, and build upon the work non-commercially, as long as the author is credited and the new creations are licensed under the identical terms.

For reprints contact: reprints@medknow.com

How to cite this article: Chakraborty D, Das P, Dinda AK, Sengupta U, Chakraborty T, Sengupta J. A comparative study of homoeopathic medicine - *Sulphur* with the Multidrug therapy in the treatment of paucibacillary leprosy. Indian J Res Homoeopathy 2015;9:158-66.

INTRODUCTION

Leprosy is a chronic granulomatous disease caused by the bacillus *Mycobacterium leprae* which is still endemic in various parts of the world. It primarily Leprosy Division, Institute of Health Studies & Rehabilitation, Durgapur,
¹Department of Immunology,
Rajendra Memorial Institute of
Medical Sciences, (ICMR) Patna,
²Department of Pathology, All
India Institute of Medical Sciences,
New Delhi, ³Specialist, Diagnostic
Pathology Division, Regional
Disease Diagnostic Laboratory (ER)
I A H &V B, Government of West
Bengal, Kolkata, India

Address for correspondence:
Dr. D. Chakraborty, Institute
of Health Studies and
Rehabilitation, 27 Tagore Avenue,
Durgapur - 713 204, West Bengal,
Kolkata, India. E-mail: ihsrindia@
gmail.com

Received: 22-12-2015 **Accepted:** 10-09-2015

Chakraborty, et al.: Comparative study between Sulphur and MDT for treatment of paucibacillary leprosy

affects the skin and peripheral nerves. Clinical presentation depends on the patient's immune status at the time of infection and during the course of the disease.

the implementation of Multidrug Therapy (MDT), the prevalence of the disease has remarkably gone down. Incidence refers to the number of newly detected case in the same period and population (1). Despite an efficient MDT coverage, new case detection rate remains at 4.41 per 10,000 as revealed from a survey conducted in year 2009 in selected endemic districts of two states.[1] Despite an efficient MDT coverage, new case detection rate remains at 4.41/10,000 as revealed from a survey conducted in the year 2009 in selected endemic districts of two states. However, National Leprosy Eradication Programme report revealed that the new case detection rate has declined further as shown 9.98/100,000 in 2013-14.[2-4] and a significant percent of these are children.[4-7] After completion of MDT for 6 month in paucibacillary (PB) leprosy and 1 year in multibacillary (MB) leprosy, clinically most of the patients do not feel cured because of the existence of the symptoms of lesion for a long time. Further viable *M. leprae* have been convincingly detected from such lesions after completion of MDT.[19,20] Due to this therapy persisters may get an opportunity for relapse^[20,21] and resistant organisms may propagate slowly to infect a host with the primary resistant organism.[8,9] Studies from India and Mali showed that patients with a very high initial bacterial load (bacterial index more than 4+ on skin smear) have higher relapse rates (4-7/100 person years) and these relapses may occur late (averaging 5 years after treatment).[10] Therefore, all these factors might be playing an important role in the efficacy reduction of incidence rate in endemic population in India.

In leprosy, the peripheral neuropathy is caused by the *M. leprae* and its accompanying immunologic events. The course and sequelae of the immunologic events often extend many years, may continue long after effective antimicrobial treatment and may have severely debilitating physical, social, and psychological consequences. The immune system of the host gets adversely affected, and available drugs do not promote a symptomatic recovery.

Homoeopathic medicine is known to cure or improve the clinical symptoms of many chronic diseases.^[11-18] This system of medicine has recently been shown to cure allergic individuals by modulating the immune status.^[20] It has also been shown that these medicines are capable to increase the number of CD4+ T cells in AIDS patient.^[16] In the recent past, a randomized double blind clinical controlled trial conducted on multidrug treated leprosy patients who have been released from treatment has demonstrated remarkable success in the treatment of chronic ulcer and loss of sensation.^[17] It has been reported that the some homoeopathic medicine does possess reversal efficacy of peripheral nerve function in leprosy.^[18,19]

Leprosy still poses major therapeutic challenges. It has been reported that a substantial number of patients with PB leprosy may still have active skin lesions at the end of treatment because of the continuing immune responses though this does not denote failure of treatment.^[21]

A clinical trial was undertaken to prove and compare the efficacy of homoeopathic medicine with MDT for the cure of leprosy.

MATERIALS AND METHODS

In compliance with the WHO guideline on clinical research trial, this trial was registered with Clinical Trial Registry – India (www.ctri.nic.in), Registration No. CTRI/2008/091/000080 Dated – 25.11.2008. This project was approved by the IEC of this Institute and subsequently by the Ministry of Health and Family Welfare, Government of India. Informed written consent was obtained from all the participants included in this study.

A total of 90 patients reported with hypopigmented and hypoesthetic skin lesion with or without neural pain between the period, 'June to August 2007' were enlisted. All these patients were examined thoroughly based on the classification on the Ridley-Jopling scale. Out of these patients, 60 confirmed borderline tuberculoid (BT) leprosy patients of the age 14 years of age to <60 years were registered under this trial. All the patients were allotted a precoded number, randomly and equally divided into two groups. One group (Group A) was treated with *Sulphur* in 200c potency in liquid *per os* once in the week for 2 years.

The selection of *Sulphur* was based on the cardinal sign and symptoms of shown by Tuberculoid leprosy (TT) and BT leprosy patients, mainly sensory loss

Chakraborty, et al.: Comparative study between Sulphur and MDT for treatment of paucibacillary leprosy

over the lesion area due to damage of peripheral nerve by *M. leprae*. The signs and symptoms simulate the indication of sulfur are listed below.

Indication of Sulphur

- 1. In leprosy sign and symptoms exhibit through various types of skin patches which are dry with complete loss of sensation. Sensory loss is due to damage of peripheral nerve by *M. leprae*
- 2. *Sulphur* is the king of anti-psoric medicine having special affinity for the skin and nervous system
- 3. Characteristic skin symptoms of *Sulphur* are very similar to the skin lesion of tuberculoid type of leprosy which are almost dry and scaly
- 4. *Sulphur* patient subjected to venous plethora manifested by redness of skin which is similar to erythematous lesion of BT leprosy
- 5. *Sulphur* frequently arouses the reactionary power of the organism^[23] and make the organ reactive
- 6. Skin has symptoms as burning sensation on hands and feet
- 7. Physically, most of the patients are weak, unhealthy and dirty. Mentally they are always found irritable and forgetful.

Leprosy is the mother of chronic miasm, psora, so an indication of *Sulphur* prompted to be selected for the treatment of a tuberculoid type of leprosy cases.

The other group (Group B) received PB regimen. This regimen includes Rifampicin 600 mg once monthly and dapsone 100 mg daily for 6 months as recommended by WHO.

After registration all the patients were subjected for detail clinical examination and clinical sign were recorded in details by a dermatologist and physiotherapist. During the study, all the patients were subjected for clinical examination every 6 month interval. Slit skin smear was done in each patient of both the groups at the time of registration and at the end of 2 years.

To assess the immunological status or cell-mediated immune state in leprosy patients across the spectrum of disease, Lepromin test was carried in each patient of both the groups at the time of registration and at the end of 2 years using Dharmendra antigen, a suspension of defatted leprosy bacilli first reported by Dharmendra.^[24] It was further standardized by bacterial count.^[25] This antigen evokes an early as well as late reaction with an intradermal dose of 0.1 ml. Early reaction (Fernandez) was read after 48 to 72 hour and late reaction (Mitsuda) after 21 to 28 days of inoculation over the flexor surface of

the right forearm. Induration of 5 mm and above with erythema of 10 mm or more was considered as positive. The early responses were graded as erythematous edema doubtful E (<5 mm), 1+ (5–9 mm), 2+ (10–14 mm) and 3+ (15 mm and above). The absence of any response was considered negative. Similarly, late response graded as lack of evident response negative (-ve). Elevation or infiltration 3 o 4 mm doubtful (\pm) nodule (5 mm) 1+, 5 mm to 10 mm, and 2+, 10 mm above, 3+.

For the histopathologic study, using a 6 mm punch, skin biopsy was taken from the edge of the lesional area before the onset of treatment and at the end of treatment. The biopsies were fixed in 10% buffered formalin and processed. Five micron thick paraffin sections were cut and stained with hematoxylin and eosin, modified Fite-Faraco method for demonstration of lepra bacilli in tissue sections. [26] All the biopsies were given coded number and evaluated under a light microscope by three pathologists independently to avoid any bias on interpretation among pre- and post-treatment biopsies.

At the end of 2 years, on completion of treatment the code allotted to the patients were disclosed to the investigators and assessor for corroborating the findings of histopathology and immunology study.

All the patient were subjected to follow-up study for another period of 2 years.

RESULTS AND DISCUSSION

Clinical Signs

The clinical signs of all the patients are presented in Table 1.

Group A (before treatment)

Single large, well defined hypopigmented, hypoesthetic dry skin lesion was noticed in almost all the patients suggestive of BT leprosy. Single well defined reddish coloured patch with elevated margin present in hand with complete loss of sensation was recorded in some patients [Figure 1a]. The appearance of the patients was, in general, dull and psychological depression was noted in most of the cases [Figure 2a]. More than one lesion was found in 11 cases. These well-defined hypopigmented, dry lesions were found on both hand and/or feet with the complete loss of sensation, perspiration, and hairs. In 6 cases, no nerve involvement was noticed.

Chakraborty, et al.: Comparative study between Sulphur and MDT for treatment of paucibacillary leprosy

Table I: Comperative study between two groups (TT/BT) treated with a homoeopathic medicine and MDT in respect of reappearance of normal skin colour

Patient treated with Sulphur (Gr - A)				Patient treated with MDT (PB) (Gr - B)			
Code	Type Regain of normal skin colour		colour	Code	ode Type Regain of normal skin colo		in colour
		Before treatment	After treatment			Before treatment	After treatment
112/08	ВТ	Hypopigmented	Normal	101/08	BT	Hypopigmented	No change
118/08	ВТ	Dry, Hypopigmented	Normal	129/08	BT	Hypopigmented	No change
127/08	ВТ	Dry, Hypopigmented	Normal	102/08	BT	Dry, Hypopigmented	Disappeared
130/08	ВТ	Well marked Hypopigmented	Area decreased	105/08	BT	Dry, Hypopigmented	No change
131/08	ВТ	Dry, Hypopigmented	Normal	107/08	BT	Dry, Hypopigmented	No change
133/08	ВТ	Hypopigmented	Normal	108/08	BT	Well marked	Area decreased
136/08	ВТ	Hypopigmented	Normal	109/08	BT	Well marked copper coloured	No change
145/08	ВТ	Erythromatous with elevated margin	Normal	114/08	BT	Dry,Hypopigmented	No change
146/08	ВТ	Well marked, copper coloured	No change	120/08	BT	Hypopigmented	No change
152/08	ВТ	Dry, Hypopigmented	Normal	124/08	BT	Dry, Hypopigmented	No change
159/08	BT	Erythromatous with elevated margin	Normal	123/08	BT	Dry, Hypopigmented	No change
283/08	ВТ	Dry, Hypopigmented	Normal	140/08	BT	Dry, Hypopigmented	No change
168/08	ВТ	Dry, Hypopigmented	Normal	143/08	BT	Dry, Hypopigmented	No change
183/08	ВТ	Copper coloured	Normal	151/08	BT	Dry, Hypopigmented	No change
190/08	ВТ	Dry, Hypopigmented patch	Normal	156/08	BT	Erythromatous with elevated margin	No change
191/08	BT	Dry, Hypopigmented patch	Normal	157/08	BT	Erythromatous with elevated margin	No change
113/08	ВТ	Blackish patch	Normal	163/08	BT	Dry, Hypopigmented	New Blister developed
144/08	ВТ	Hypopigmented	Normal	166/08	BT	Copper coloured patch	No change
202/08	ВТ	Dry, Hypopigmented	Normal	170/08	ВТ	Erythromatous patch	No change
209/08	ВТ	Hypopigmented	Normal	176/08	ВТ	Erythromatous with elevated margin	No change
211/08	ВТ	Hypopigmented	Normal	185/08	ВТ	Dry, Hypopigmented patch	No change
221/08	ВТ	Dry,Hypopigmented	Normal	193/08	ВТ	Hypopigmented	No change
232/08	ВТ	Hypopigmented	Normal	177/08	ВТ	Erythromatous patch	Disappear
237/08	ВТ	Dry,Hypopigmented	Normal	204/08	BT	Dry,Hypopigmented	No change
240/08	ВТ	Hypopigmented	Normal	216/08	ВТ	Dry,Hypopigmented	No change
246/08	ВТ	Dry,Hypopigmented	Normal	225/08	BT	Dry,Hypopigmented	No change
128/08	ВТ	Erythromatous with elevated margin	Normal	230/08	ВТ	Dry,Hypopigmented	No change
139/08	ВТ	Dry,Hypopigmented	Normal	235/08	BT	Dry,Hypopigmented	No change
138/08	ВТ	Well marked dry, Hypopigmented patch	Normal	241/08	BT	Dry,Hypopigmented	Disappeared
117/08	ВТ	Dry,Hypopigmented	Normal	245/08	ВТ	Dry, Hypopigmented	No change

TT: Tuberculoid leprosy, BT: Borderline Tuberculoid, MDT: Multidrug Therapy, PB: Paucibacillary

Group A (after treatment)

After treatment, in 96.6% cases, the hypopigmented patch disappeared. The reappearance of normal skin color was gradual. Initially, at the end of 6 months the lesion was found to be less shiny. After 1 year of treatment all the hypopigmented patches nearly disappeared. At the end of 1½ years, the skin regained its normal texture and color and was found almost normal [Figure 1b]. Regain of sensation was recorded. Touch sensation was recovered first, and then pain and gradually heat and cold. The appearance was normal and no dullness or psychological depression was noted [Figure 2b]. The condition of the nerve was normal in all the cases except 2 cases.

Group B (before treatment)

The subjects of this group showed clinical signs identical to Group A. Single well defined reddish colored patch on hand, feet or any other part of the body was recorded with complete loss of sensation [Figure 3a]. Multiple hypopigmented patches were also found to be present on hand, feet and face with loss of sensation. Muscular atrophy was noticed in 1 case. Involvement of single nerve was recorded in 3 cases.

Group B (after treatment)

The patients with single well defined reddish colored patch changed into the ill-defined patch with no regain of sensation. Muscular atrophy

Chakraborty, et al.: Comparative study between Sulphur and MDT for treatment of paucibacillary leprosy

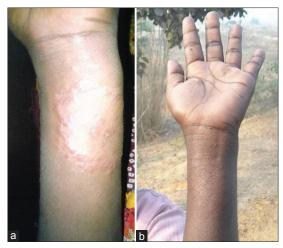

Figure 1: (a) A boderline tuberculoid case with well defined erythromatous hypo-aesthetic patches present on left hand (wrist). Shape is irregular with elevated margin. (b) After one and half year of homoeopathic treatment of a Boderline Tuberculoid case the lesion disappeared

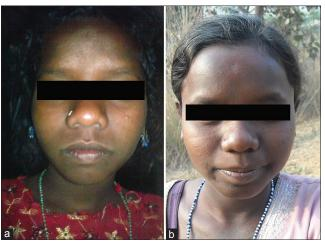

Figure 2: (a) A boderline tuberculoid case with psychological depression. (b) After completion of homoeopathic treatment the lesion completely disappeared and the patient was found to get rid off psychological depression

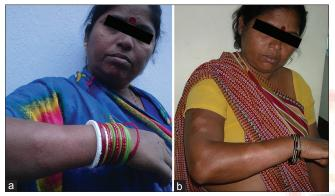

Figure 3: (a) A case of boderline tuberculoid leprosy showing well defined erythromatous hypo-aesthetic lesion in hand. (b) Photograph showing ill-defined erythromatous hypo-aesthetic lesion in hand of a Boderline Tuberculoid leprosy patient after two year of treatment with PB regimen of Multi drug

was present in 1 case. In 6.6% cases, patch almost disappeared without regain of sensation. In 94.6% cases, the hypopigmented, macular, hypoesthetic lesion remained unchanged. The clinical examination undertaken at 6 months period of interval demonstrated no change in the character of the lesion in 94.6% cases [Figure 3b]. No sweating was noted in the lesional area. Single nerve involvement was recorded in 3 cases as recorded at the time of registration.

Comparison between Groups A and B in respect of regain of sensation and reappearance of normal skin color are presented in graphical form in Graph 1 and Graph 2.

Slit skin smear of all patients of both the groups showed the absence of any organism before and after the treatment.

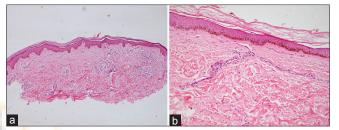

Figure 4: (a) Low power view of skin biopsy of a BT patient showing presence of multiple granuloma in the subepidermal region (H and E). (b) Extensive reduction in granuloma size. Cellular collection in the form of a streak and absence of infiltration around skin appendages are noted (H and E)

Histopathology

Group A (before treatment)

Epidermis unremarkable. Dermis showed a focal collection of lymphocytes and macrophages involving perivascular, periappendageal, and perineural spaces. Focal collection of epithelioid cell granulomas with giant cell formation was noticed in the subepidermal region [Figure 4a]. Sweat gland and sebaceous glands were found atrophied in many cases. Nerve fibers appeared swollen and infiltrated by lymphocytes in some cases.

Group A (after treatment)

In general, epidermis appeared unremarkable. Mild collagenization was noticed in the dermis. In dermis extensive reduction in granuloma sizes were recorded [Figure 4b]. No cellular infiltration around skin appendages was noticed. In some cases cellular collection in the form of a streak noted.

After 2 years, epidermis appeared unremarkable. Dermis showed normal appearance with dermal

appendages and nerve twigs. No nerve infiltration was seen. Sweat glands and hair follicles were well defined. In some cases, mild collagenization was noticed in the dermis.

Group B (before treatment)

Sections showed a picture of hyperkeratosis and acanthosis of the epidermis. Dermis showed perineural, intraneural and periappendageal accumulation of macrophage cell and few epithelioid cells in granuloma formation. In 3 cases, multiple granuloma just below the epidermis and in the deep

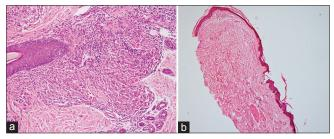

Figure 5: (a) A huge granuloma in the dermis extending upto skin appendages including hair follicle. Essentially a macrophage granuloma interspersed with a few lymphocytes (H and E). (b) Lower power view of the skin section showing resolution of all granuloma (H and E)

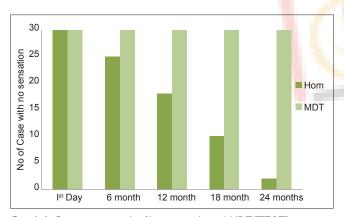

Graph I: Comparative study of homoeopathy and MDT [TT,BT] in respect of regain of sensation

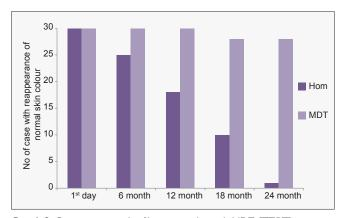

Graph 2: Comparative study of homoeopathy and MDT [TT,BT] inrespect of Reappearence of nofmal skin colour

dermis were seen. Flattening of the rete pegs of the epidermis was also noted [Figure 5a]. The presence of acid fast bacilli in the form of clusters and globi all throughout the granuloma was recorded in 1 case.

Group B (after treatment)

Most of the tissue section showed mild hyperkeratosis, acanthosis of the epidermis. Dermis showed perivascular, periappendegeal and perineural accumulation of lymphocyte and few epitheloid cell in granuloma formation. In other cases, sections showed unremarkable epidermis. In dermis mild periappandageal, perivascular. and perineural lymphocyte accumulation were seen. No granuloma was seen [Figure 5b].

A comparison in respect of two cardinal signs of two study group is presented in Table 1.

Immunology

Lepromin reaction

Before treatment almost all patients of Group A standardized Dharmendra antigen lepromin evoked both early (48–72 h) and late (3–4 weeks) skin reactions.

After 2 years in a patient of Group A lepromin reaction was found positive in all cases ranging from 13 mm to 21 mm in early.

Almost all patients of Group B showed a positive reaction to lepromin (both early and late reaction).

After treatment, all the patients of Group B evoked both early and late reaction to lepromin.

Leprosy still poses a major therapeutic challenge to the researchers because the immune system of the host gets adversely affected. Leprosy is a dreaded disease because of the deformities and disabilities. caused by immunological reactions against *M. leprae* antigens. Successful treatment should also prevent or heal deformities and disabilities. Unfortunately, people remain at risk because of neuropathy resulting from such reactions during and even after successful multidrug treatment.

In this study, an attempt was made to compare the efficacy of MDT therapy PB and homoeopathic medicine – *Sulphur* for treatment of BT leprosy with reference to clinical signs, bacterial index, histopathological and immunological study like lepromin reaction. The study showed that MDT

therapy (PB regimen) and homoeopathic medicine were found equally effective as histopathology of skin showed no granulomatous lesion. The lepromin status in both MDT regimen and homoeopathic medicine were same. The most significant clinical sign observed in all cases treated with *Sulphur* was reappearance of normal skin color and regain of loss of sensation of the skin lesion.

The finding of this study suggested that the homoeopathic treatment may be adopted to treat fresh cases of PB leprosy. This single remedy in Homoeopathy employed in the treatment of PB leprosy can be augmented with MDT.

The loss of sensation and loss of normal skin color of the lesion are the chief cause of stigma encountered by leprosy affected person. At present, there is no treatment available for regain of sensory loss. In this study a single medicine, *Sulphur* used in the treatment of PB leprosy has been found potential to reverse the loss of sensation and loss of normal skin color of the lesion, in addition, to their bactericidal action.

We would suggest for further follow-up studies that the finding suggestive of regain of sensation in both PB and MB cases should be compared and objectively documented to get the percentage of regain or any improvement by electromyoneurography and starch iodine testing. Due to lack of resources available, our study lacks confirmation of these histopathological findings of nerve regeneration with Mallory trichrome stain and Congo Red stain with polarizing microscopy.

CONCLUSION

In leprosy, after completion of MDT for 6 months in PB leprosy, clinically most of the patients do not feel cured because of the existence of their skin symptoms for a long time. The hypopigmented and hypoesthetic skin lesion is the root cause of social stigma a leprosy patient encounters though out their life.

The patients of PB leprosy could get rid of the skin symptoms if this treatment with *Sulphur* is also given.

Acknowledgments

This work is a part of a project 'Role of Homoeopathic medicines in up-regulation of host immunity using leprosy disease model' funded Ministry of Health and Family Welfare, Government of India. The authors express thankfulness to the

Secretary, Ministry of AYUSH, Government of India for providing fund for the project. The authors are grateful to the Director General, Central Council for Research in Homoeopathy for providing technical guidance.

Financial Support and Sponsorship

The trial was funded by the Ministry of AYUSH, Government of India under EMR scheme.

Conflicts of Interest

The authors have obtained appropriate patient consent for the information published in this article.

REFERENCES

- Feenstra P. "Elimination" of leprosy and the need to sustain leprosy services, expectations, predictions and reality. Int J Lepr Other Mycobact Dis 2003;71:248-56.
- Kumar A, Husain S. The burden of new leprosy cases in India: A population-based survey in two states. ISRN Trop Med 2013;2013:1-8.
- NLEP Progress Report for the Year; 2013-14. Available from: http:// www.nlep.nic.in/pdf/Progress%20report%2031st%20March%20 2013-14.pdf. [Visited on 2015 Jul 18].
- Update on NLEP. Towards Elimination: An Integrated Approach. Bulletin of the Hind Kusht Nibaran Sangh; April-June, 2004.
- Selvasekar A, Geetha J, Nisha K, Manimozhi N, Jesudasan K,
 Rao PS. Childhood leprosy in an endemic area. Lepr Rev 1999;70:21-7.
- Jain S, Reddy RG, Osmani SN, Lockwood DN, Suneetha S. Childhood leprosy in an urban clinic, Hyderabad, India: Clinical presentation and the role of household contacts. Lepr Rev 2002;73:248-53.
- World Health Organization. Final Push Strategy to Eliminate Leprosy as a Public Health Problem. Questions and Answers. Geneva: World Health Organization; 2003.
- Shetty VP, Suchitra K, Uplekar MW, Antia NH. Persistence of Mycobacterium leprae in the peripheral nerve as compared to the skin of multidrug-treated leprosy patients. Lepr Rev 1992;63:329-36.
- Shetty VP, Wakade A, Antia NH. A high incidence of viable Mycobacterium leprae in post-MDT recurrent lesions in tuberculoid leprosy patients. Lepr Rev 2001;72:337-44.
- Girdhar BK, Girdhar A, Kumar A. Relapses in multibacillary leprosy patients: Effect of length of therapy. Lepr Rev 2000;71:144-53.
- 11. Reilly D, Taylor MA, McSharry C, Aitchison T. In homeopathy a placebo response? Lancet 1986;2:881-5.
- 12. Gibson S, Gibson R. Homeopathy for Everyone. Harmonsworth: Penguin Books Ltd.; 1987.
- Chakraborty D, Adhikari HK. Leprometous leprosy. Vol. 9. Switzerland: Homoeopathic Links; 1996. p. 7-9.
- Chakraborty D, Adhikari HK. Curative role of homeopathy in leprosy. J Sci Homeopath 1996;2:48-52.
- Bellavite P, Lussignoli S, Sernizzi M, Ortolani R, Signorini A. The similia principle. From cellular models to regulation of homeostasis. Br Homeopath J 1997;86:73-85.
- Rastogi DP, Singh VP, Singh V, Dey SK, Rao K. Homeopathy in HIV infection: A trial report of double-blind placebo controlled study. Br Homeopath J 1999;88:49-57.
- 17. Chakraborty D, Chakraborty T, Das S, Sengupta J. A randomized double blind clinical trial of a homoeopathic medicine in the treatment of traphic ulcer and neuropathy in leprosy. Indian J Res Homoeopathy
- 18. Chakraborty D, Chakraborty T. Treatment of Planter Ulcer in

- Leprosy. Proceeding of the Asian leprosy Congress, Agra, India; 9-13 November, 2000.
- Chakraborty D, Dutta S, Chakraborty T. Trail of Homeopathic Medicine in the Prevention of Disability Proceedings of the 16th International Leprosy Congress, Held in Salvador, Brazil in 4-9th August, 2002.
- Reilly D, Taylor MA, Beattie NG, Campbell JH, McSharry C, Aitchison TC, et al. Is evidence for homoeopathy reproducible? Lancet 1994;344:1601-6.
- 21. Lockwood DN, Kumar B. Treatment of leprosy. BMJ 2004;328:1447-8.
- Ridley DS, Jopling WH. Classification of leprosy according to immunity. A five-group system. Int J Lepr Other Mycobact Dis 1966;34:255-73.
- Boericke W. A Pocket Manual of Homoeopathic Materia Medica.
 9th ed. Maryland: Sett Dey and Co.; 1976. p. 620, 622, 632, 634.
- Dharmendra, editor. The nature of the lepromin reaction. The lepromin test. In: Leprosy. Vol. 2. Bombay: Samant and Company; 1985. p. 999-1061.
- Sengupta U, Ramu G, Desikan KV. Assessment of Dharmendra antigen. II. Standardisation of the antigens. Lepr India 1979;51:316-22.
- Becx-Bleumink M, Berhe D. Occurrence of reaction, their diagnosis and management in leprosy patients treated with multidrug therapy; experience in Leprosy Control Program of the All Africa Leprosy and Rehabilitation Training Centre (ALEWRT) in Ethiopia. Int J Lepr

- 1992:60:173-84.
- 27. Jopling WH. Leprosy stigma. Lepr Rev 1991;62:1-12.
- Hastings RC, Ridley DS, Job CK. The pathology of leprosy. In: Hastings RC, editor. Leprosy: Medicine in the Tropics. Edinburgh: Churchill Livingstone; 1985.
- 29. Palande DD. Nerve involvement in leprosy. Prevention and management of deformities: Need for a paradigm-shift. Lepr Rev 1994;65:161-4.
- Van Brakel WH, Khawas IB. Nerve damage in leprosy: An epidemiological and clinical study of 396 patients in west Nepal – Part 1. Definitions, methods and frequencies. Lepr Rev 1994;65:204-21.
- Richardus JH, Finlay KM, Croft RP, Smith WC. Nerve function impairment in leprosy at diagnosis and at completion of MDT: A retrospective cohort study of 786 patients in Bangladesh. Lepr Rev 1996;67:297-305.
- Schreuder PA. The occurrence of reactions and impairments in leprosy: Experience in the leprosy control program of three provinces in northeastern Thailand, 1987-1995 [correction of 1978-1995].
 III. Neural and other impairments. Int J Lepr Other Mycobact Dis 1998;66:170-81.
- Croft RP, Nicholls PG, Richardus JH, Smith WC. Incidence rates
 of acute nerve function impairment in leprosy: A prospective cohort
 analysis after 24 months (The Bangladesh Acute Nerve Damage
 Study). Lepr Rev 2000;71:18-33.

मूल लेखः पॉसिबेसिलरी कुष्ठ के उपचार में बहु—औषधि के साथ एक होम्योपैथिक औषधि — सल्फर — का एक तुलनाकारी अध्ययन

पृष्ठभूमि:

पॉसिबेसिलरी कुष्ठ के ऐसे रोगियों की संख्या उल्लेखनीय <mark>होती है जिनमें बहु</mark>—औषधि (एम डी टी) उपचार के समापन पर भी सक्रिय त्वचा विक्षतियां हो सकती हैं। ऐसा सतत प्रतिरक्षा अनुक्रिया के कारण होता <mark>है,</mark> हालांकि यह उपचार की विफलता निरूपित नहीं करता है। कुष्ठ को पूर्णतः ठीक करने के लिए एमडीटी के साथ एक होम्योपैथिक औषधि की प्रभाविकता की तुलना करने हेतु एक नैदानिक परीक्षण संचालित किया गया।

लक्ष्य

डब्ल्यूएचओ दिशानिर्देशों के अनुपालन में, पॉसिबेसिलरी कुष्<mark>ठ के</mark> उ<mark>पचार में बहु—</mark>औषधि के साथ एक होम्योपैथिक औषधि – सल्फर – का एक तलनाकारी अध्ययन किया गया।

सामग्रियां एवं विधियांः

सूचीबद्ध किए गए कुल 90 रोगियों में से, 14 वर्ष से लेकर 60 वर्ष से कम आयु के ऐसे 60 रोगियों को इस परीक्षण के अंतर्गत पंजीकृत किया गया जिनमें सीमावर्ती ट्यूबरकुलॉइड (बीटी) कुष्ठ की पुष्टि हुई थी। सभी रोगियों को एक पूर्वकोडित संख्या यादृच्छिक रूप से आबंटित कर दो समूहों में बराबर—बराबर बाँट दिया गया। एक समूह का उपचार प्रति सप्ताह एक बार मुख मार्ग से, द्रव में 200 शक्ति वाले सल्फर द्वारा दो वर्षों तक किया गया एवं दुसरे समूह को डब्ल्यूएचओ द्वारा अनुशंसित पॉसिबेसिलरी (पीबी) उपचार योजना प्राप्त हुई। दो वर्ष समाप्त होने पर परिणामों की संपुष्टि की गई।

परिणामः

अध्ययन ने दर्शाया कि एमडीटी चिकित्सा (पीबी उपचार योजना) एवं होम्योपैथिक औषधि समान रूप से प्रभावी पाईं गईं क्योंकि त्वचा के ऊतकविकृ तिविज्ञान ने कोई ग्रेनुलोमेटस विक्षति नहीं दर्शाई। सल्फर से उपचारित सभी प्रकरणों में प्रेक्षित हुआ सर्वाधिक उल्लेखनीय नैदानिक संकेत त्वचा के सामान्य रंग का पुनः उभरना तथा त्वचा विक्षति में संवेदना की पुनः प्राप्ति था।

निष्कर्षः

एमडीटी चिकित्सा (पीबी उपचार योजना) एवं होम्योपैथिक औषधि समान रूप से प्रभावी पाईं गईं। यदि एमडीटी के साथ सल्फर का उपचार भी दिया जाए तो पॉसिबेसिलरी कृष्ट के रोगी त्वचा संबंधी लक्षणों से मृक्ति पा सकते हैं।

Estudio comparativo de un medicamento homeopático, *Sulphur*, con la terapia multifármaco en el tratamiento de la lepra paucibacilar

Fundamentos: Un número considerable de pacientes con lepra paucibacilar sigue teniendo lesiones cutáneas activas tras la terapia multifármaco (TMF), debido a las continuas respuestas inmunitarias, pese a que ello no signifique el fracaso del tratamiento. Se ha realizado un ensayo clínico para comparar la eficacia de un medicamento homeopático con la TMF en la curación de la lepra.

Objetivo: Cumpliendo con las directrices de la OMS, hacer un estudio comparativo delefects de un medicamento homeopático, *Sulphur*, con la terapia multifármaco en el tratamiento de la lepra paucibacilar.

Materiales y métodos: De un total de 90 pacientes registrados, en este ensayo, se incluyeron 60 pacientes con una lepra tuberculoide borderline (TB) de edades comprendidas entre los 14 y los 59 años. Todos los pacientes fueron asignados a un número precodificado, y aleatorizados y divididos por igual en dos grupos. Un grupo recibió *Sulphur* a la potencia de 200 por vía oral en líquido, una vez a la semana durante dos años, mientras que el otro grupo recibió la pauta paucibacilar (PB) según recomienda la OMS: al final de los dos años, se analizaron los resultados.

Resultados: El estudio mostro que la TMF (pauta PB) y el medicamento homeopático fueron igual de eficaces, dado que la histopatología de la piel no mostró lesiones granulomatosas. El signo clínico más significativo observado en todos los casos tratados con *Sulphur* fue la reaparición de un color cutáneo normal y la recuperación de la sensibilidad perdida de las lesiones de la piel.

Conclusiones: La TMF (pauta PB) y el medicamento homeopático fueron igual de eficaces. Los síntomas cutáneos podrían desaparecer en los pacientes con lepra paucibacilar, si el tratamiento con *Sulphur* también se administra con TMF.

